

Structures of Nose

Nasal cavity

Naris

Superior

Middle

Inferior

Nasal conchae

Auditory tube aperture



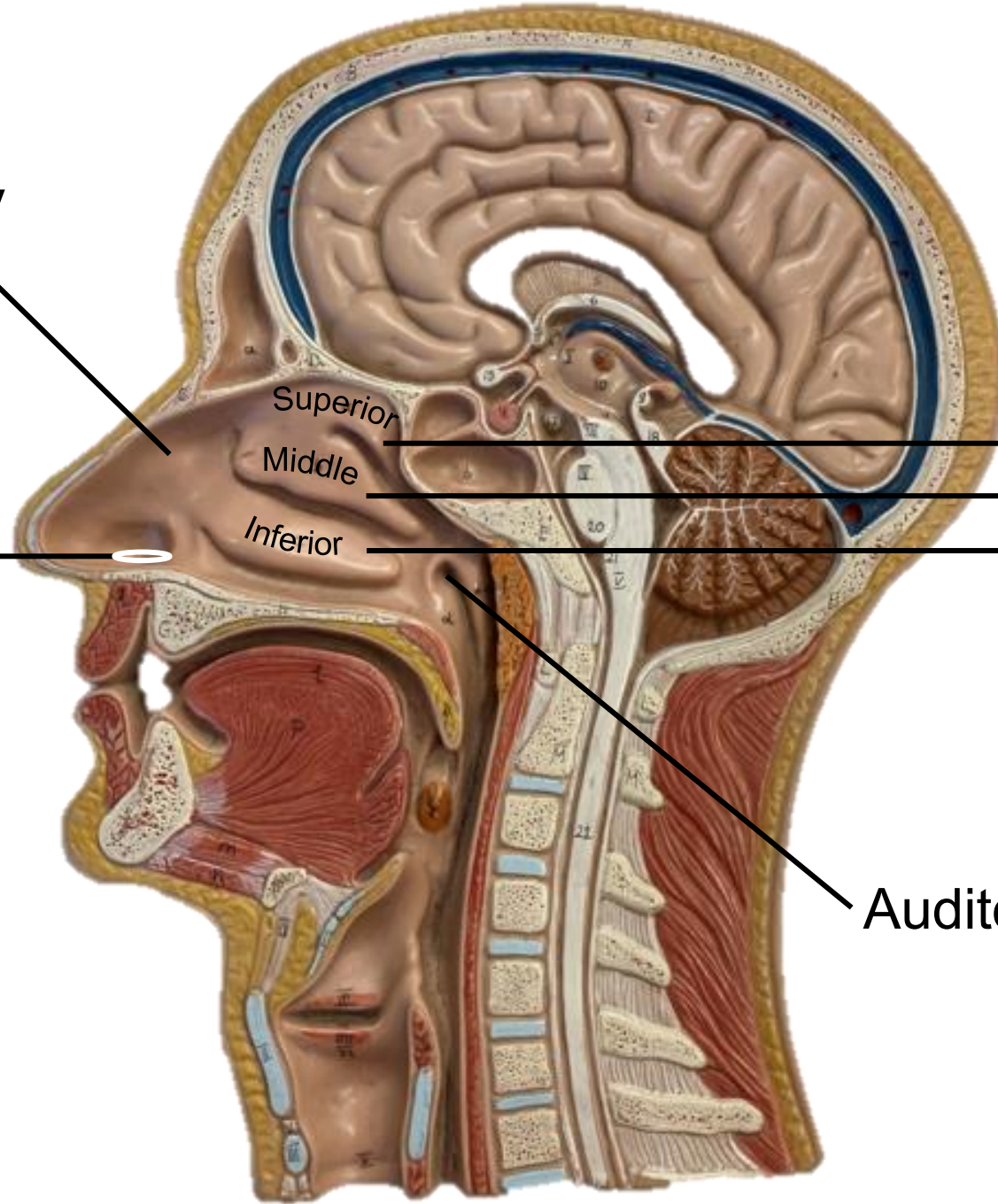

Structures of Oral Cavity

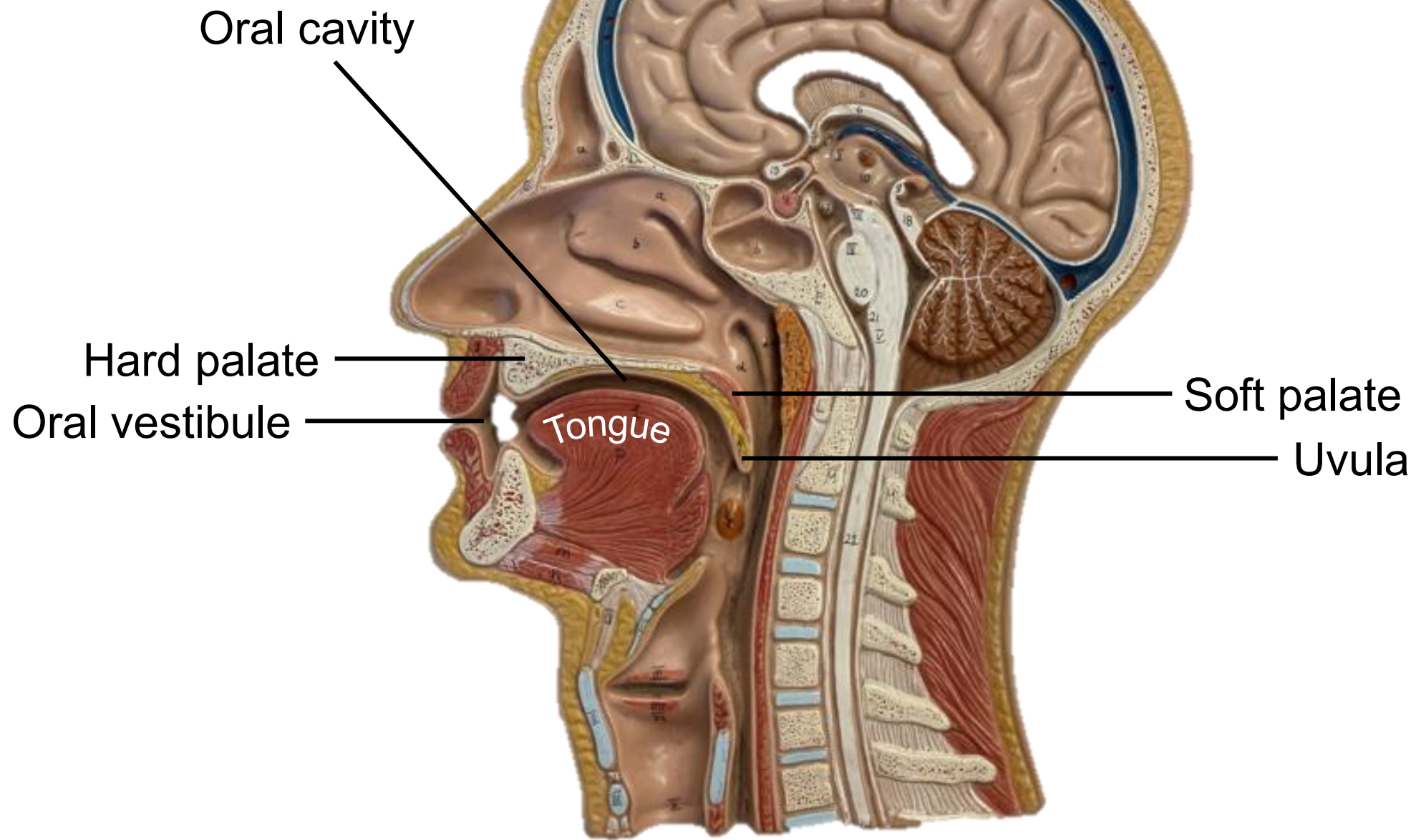

Structures of Pharynx



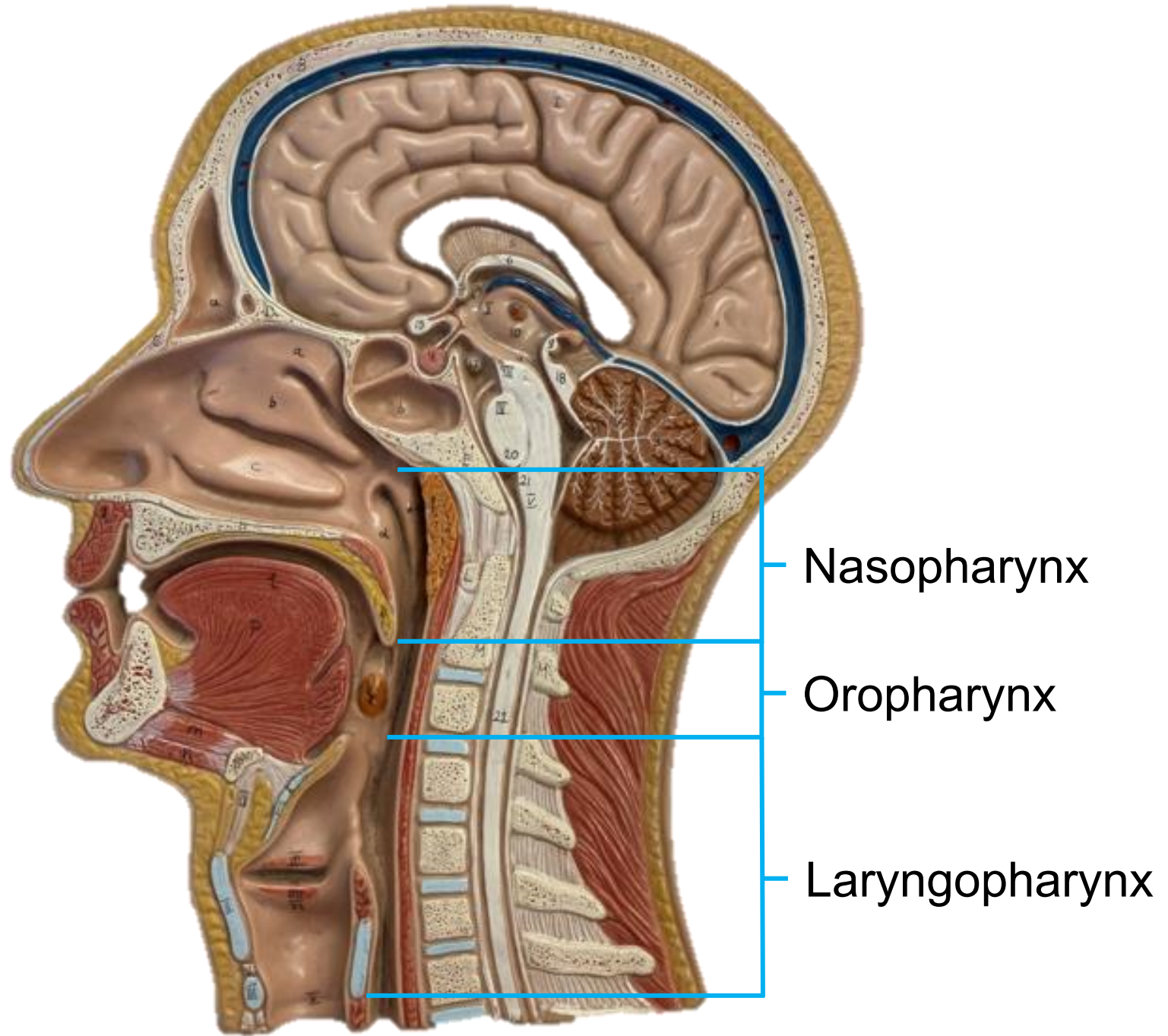

Tonsils

Lingual tonsil

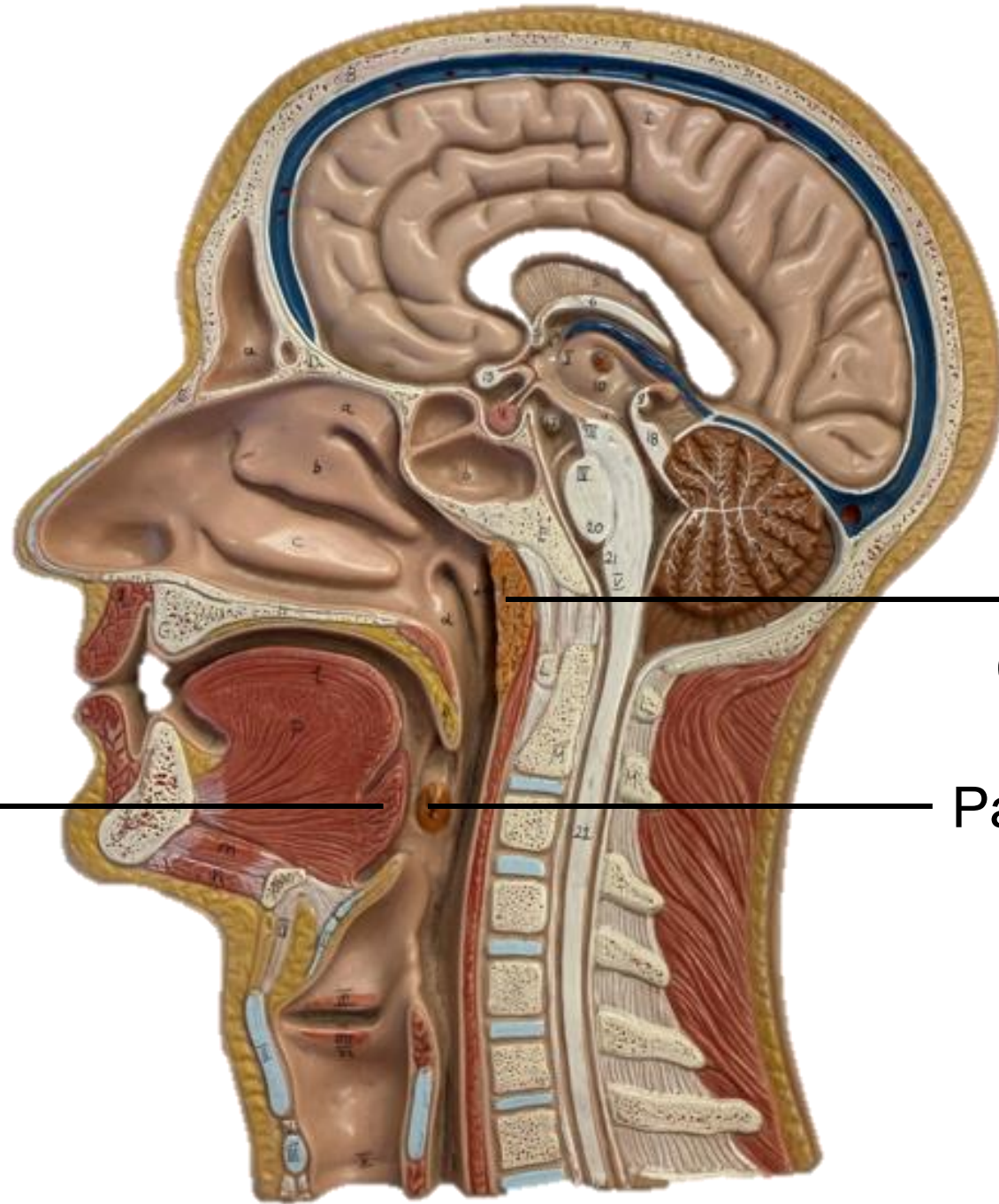

Pharyngeal
(adenoid) tonsil

Palatine tonsil



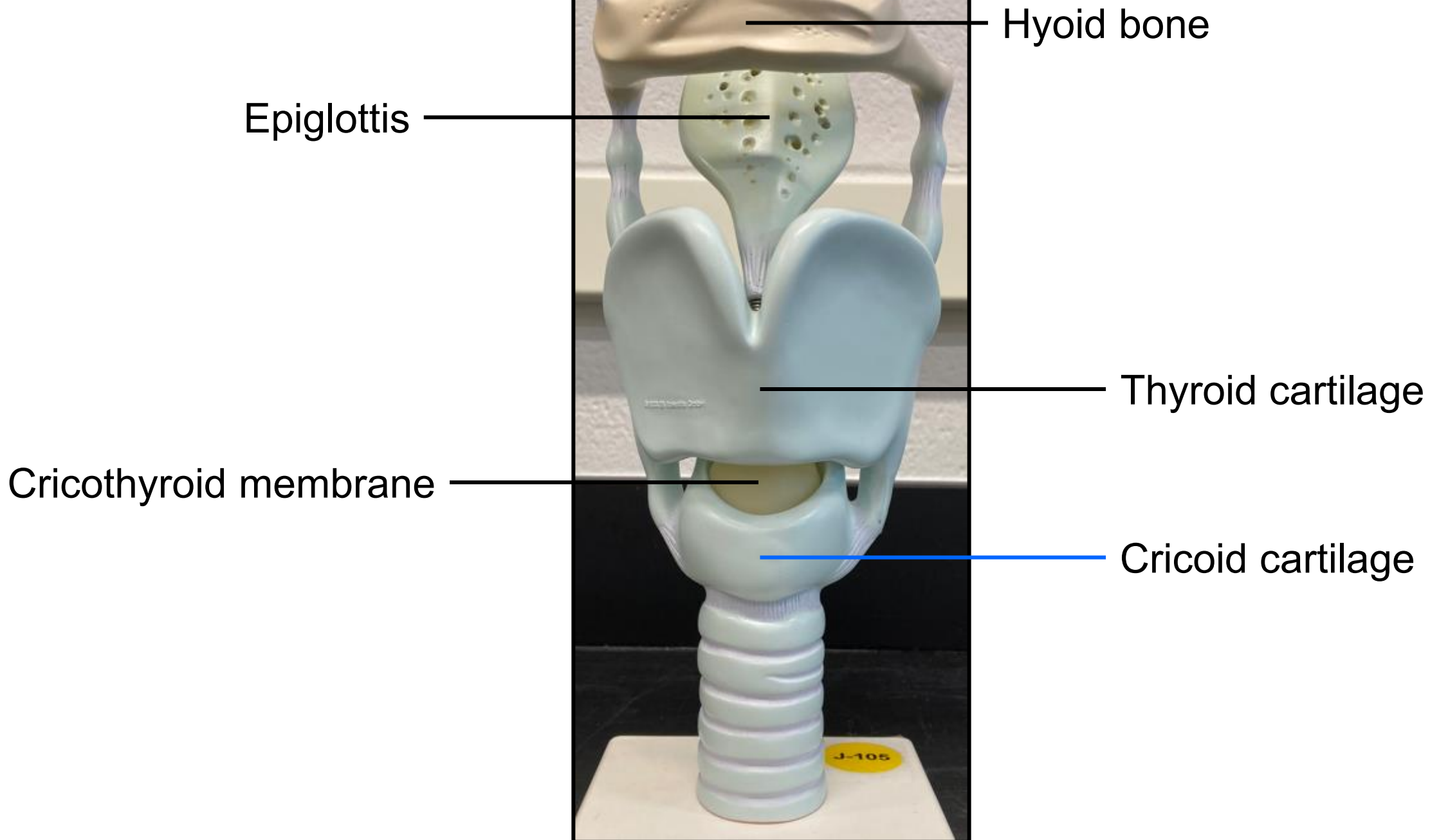

Structures of Larynx – Posterior View



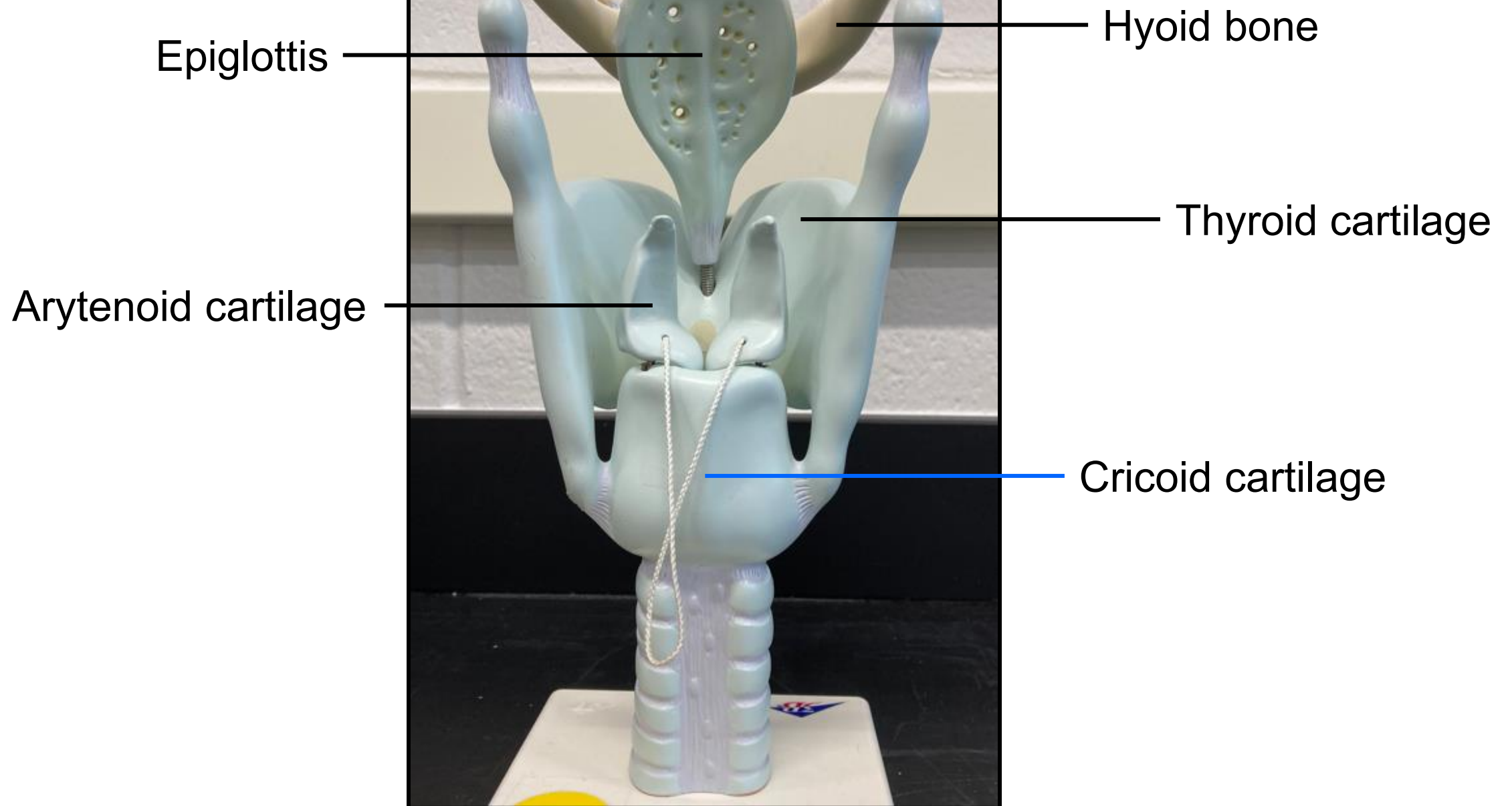

Structures of Larynx – Sagittal View



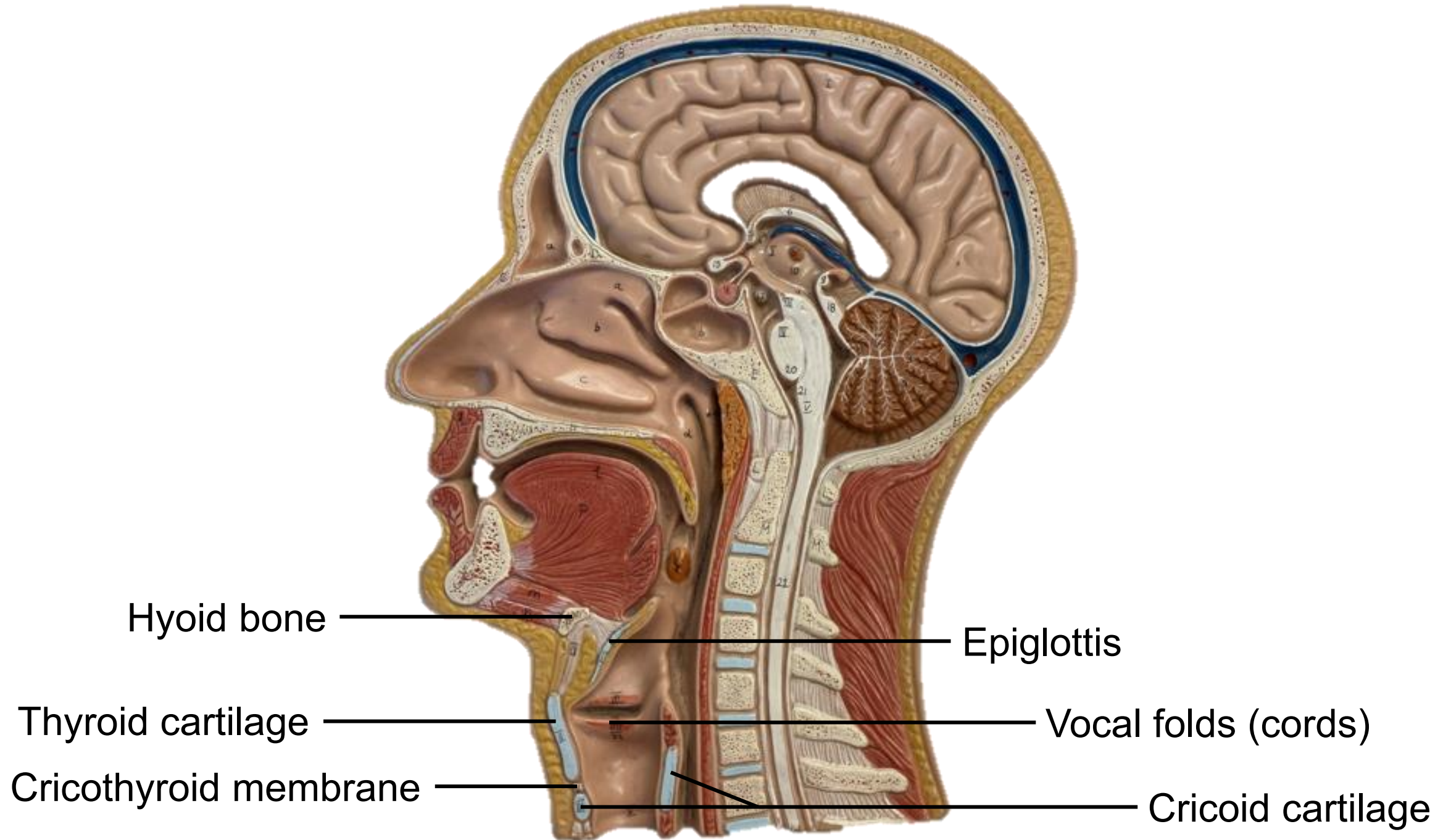

Structures of Tracheobronchial Tree

Bronchus (singular)

Bronchi (plural)

Bronchi

Right bronchus

Left bronchus

Trachea



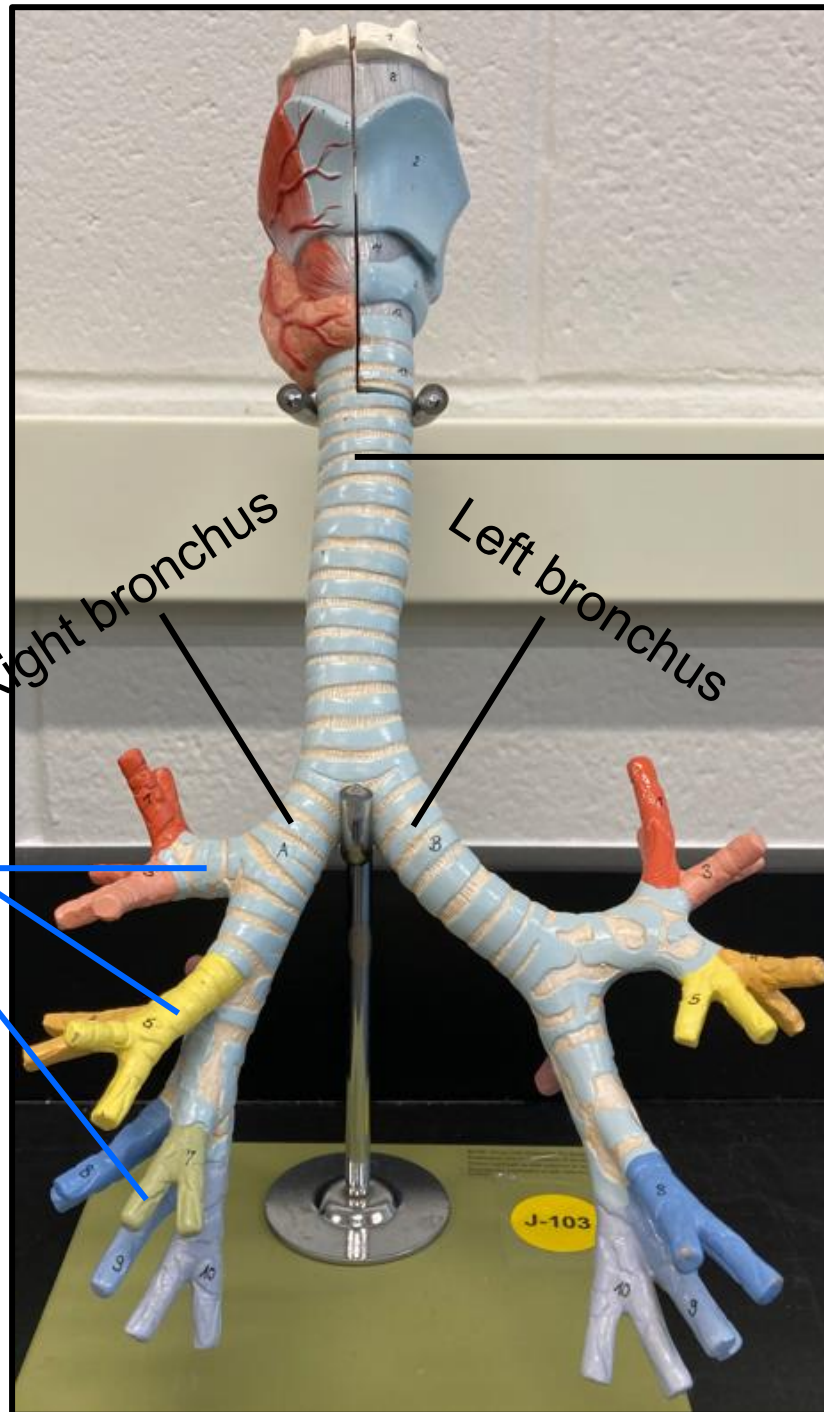

Structures of Tracheobronchial Tree



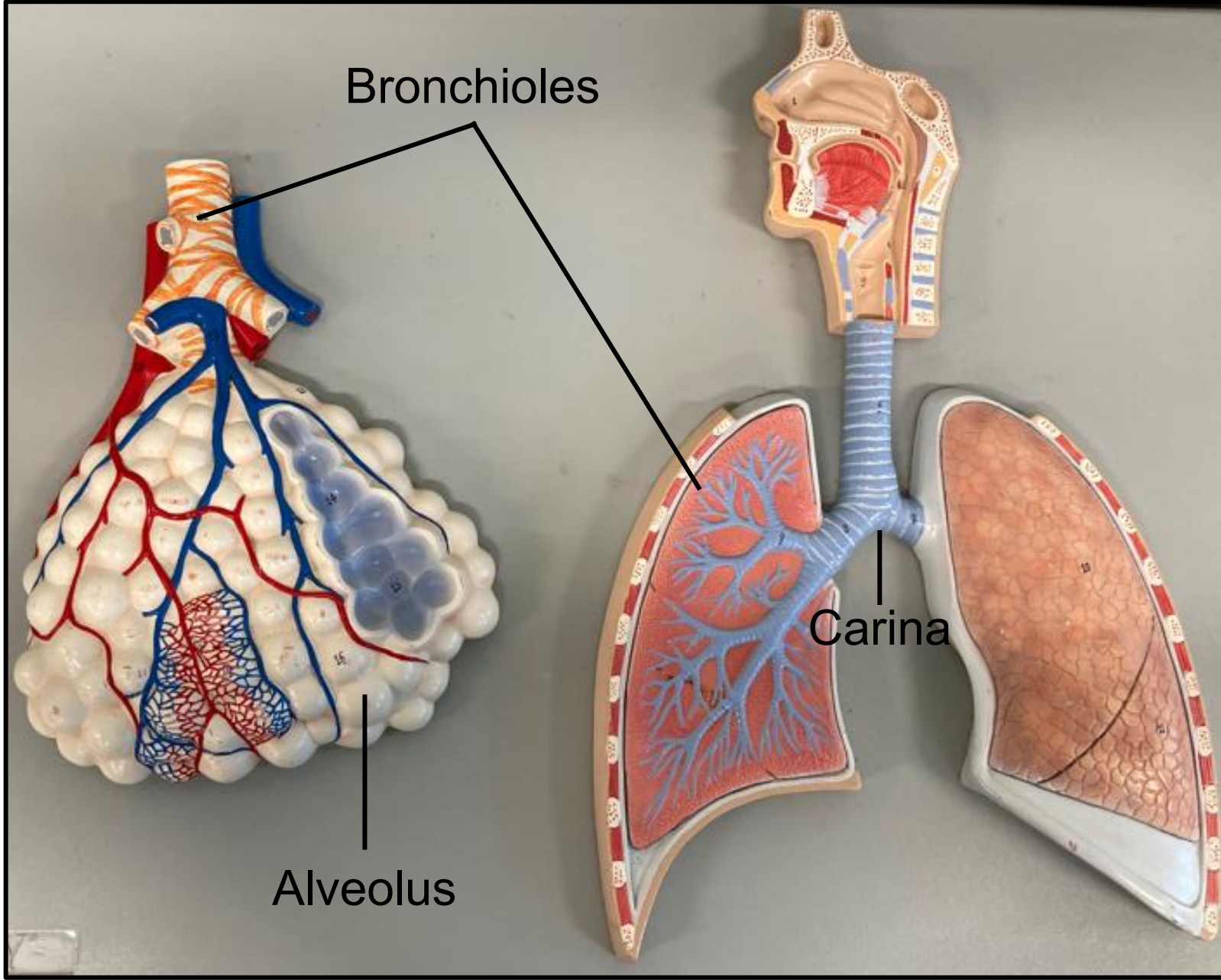

Lung Lobes and Fissures

